



www.elsevierhealth.com/journals/jinf

# The management of non-tuberculous cervicofacial lymphadenitis in children: A systematic review and meta-analysis

Petra Zimmermann<sup>a</sup>, Marc Tebruegge<sup>b,c</sup>, Nigel Curtis<sup>c</sup>, Nicole Ritz<sup>c,d,\*</sup>

<sup>a</sup> Infectious Diseases Unit, University Children's Hospital, University of Berne, 3010 Berne, Switzerland <sup>b</sup> Academic Unit of Clinical & Experimental Sciences, Faculty of Medicine, and Institute for Life Sciences, University of Southampton, Southampton, UK

<sup>c</sup> Department of Paediatrics, The University of Melbourne, and Murdoch Children's Research Institute, The Royal Children's Hospital Melbourne, Parkville, 3052, Australia

<sup>d</sup> Infectious Diseases Unit, University Children's Hospital, University of Basel, 4031 Basel, Switzerland

Accepted 20 February 2015 Available online ■ ■ ■

KEYWORDS	<b>Summary</b> <i>Objectives</i> : Cervicofacial lymphadenitis is the most common manifestation of infec-
Non-tuberculous;	tion with non-tuberculous mycobacteria (NTM) in immunocompetent children. Although com-
Atypical;	plete excision is considered standard management, the optimal treatment remains
Mycobacteria;	controversial. This study reviews the evidence for different management options for NTM
Lymphadenitis;	lymphadenitis.
Children; Treatment; Management	<ul> <li>Methods: A systematic literature review and meta-analysis were performed including 1951 children from sixty publications. Generalised linear mixed model regressions were used to compare treatment modalities.</li> <li>Results: The adjusted mean cure rate was 98% (95% CI 97.0-99.5%) for complete excision, 73.1% (95% CI 49.6-88.3%) for anti-mycobacterial antibiotics, and 70.4% (95% CI 49.6-88.3%) for 'no intervention'. Compared to 'no intervention', only complete excision was significantly associated with cure (OR 33.1; 95% CI 10.8-102.9; p &lt; 0.001). Complete excision was associated with delayed resolution.</li> <li>Conclusions: Complete excision is associated with the highest cure rate in NTM cervicofacial lymphadenitis, but also had the highest risk of facial nerve palsy. In the absence of large, well-designed RCTs, the choice between surgical excision, anti-mycobacterial antibiotics</li> </ul>

\* Corresponding author. University Children's Hospital Basel, Spitalstrasse 33, CH-4031 Basel, Switzerland. Tel.: +41 61 704 29 94. *E-mail addresses*: petra.zimmermann@insel.ch (P. Zimmermann), m.tebruegge@soton.ac.uk (M. Tebruegge), nigel.curtis@rch.org.au (N. Curtis), nicole.ritz@unibas.ch (N. Ritz).

## http://dx.doi.org/10.1016/j.jinf.2015.02.010

0163-4453/© 2015 The British Infection Association. Published by Elsevier Ltd. All rights reserved.

and 'no intervention' should be based on the location and extent of the disease, and acceptability of prolonged time to resolution.

© 2015 The British Infection Association. Published by Elsevier Ltd. All rights reserved.

### Background

Non-tuberculous mycobacteria (NTM) are ubiquitous bacterial organisms found in water, soil and other environmental sites. Although more than 100 different species have been identified, the majority of human NTM disease is caused by fewer than 10 species.<sup>1</sup> In immunocompetent individuals NTM most frequently cause pulmonary infection, lymphadenitis, or skin and soft tissue infections.<sup>2</sup>

In children, NTM lymphadenitis is the most common manifestation with the cervicofacial region predominantly being affected.<sup>2</sup> Reports on incidence of NTM lymphadenitis range from 0.8 to 3.5 per 100 000, with highest incidence rates in children below 4 years of age.<sup>3-6</sup> These patients typically present with a slowly progressing, unilateral, non-tender enlargement of one or several lymph nodes. After approximately four weeks of lymph node enlargement, a purple discoloration of the overlying skin and fistula or sinus formation with discharge of purulent material commonly occurs.<sup>7</sup> The majority of children with NTM lymphadenitis have no systemic symptoms and extension of disease beyond the local site is rare.<sup>8</sup>

Although timely complete excision of affected lymph nodes has been considered the standard treatment for decades, <sup>8-11</sup> more recently an increasing number of studies have reported successful treatment with anti-mycobacterial antibiotics<sup>12-17</sup> or observation alone without intervention.<sup>7,18-20</sup> Against this approach is the argument that a surgical procedure is needed for confirmation of diagnosis by culture or polymerase chain reaction (PCR), as specific immunodiagnostic tests for NTM infection are currently lacking.<sup>21</sup>

The low incidence of the disease and the difficulty of confirming the diagnosis without a surgical procedure make it currently difficult to address the question of best management with a sufficiently large randomised controlled study.<sup>22</sup> The aim of this study was to perform a systematic literature review and meta-analysis to advance knowledge on the optimal management including all types of surgical interventions, antimycobacterial treatment and no intervention of NTM cervico-facial lymphadenitis in immunocompetent children.

## Methods

#### Search strategy

A systematic literature review was performed using Medline, EMBASE and Web of Science (1950—December 2013) using the search terms: (non-tuberculous OR atypical mycobacteria(l)) AND (lymphadenitis OR cervical) AND (treatment OR management). References were hand-searched for additional publications. Criteria for inclusion of publications were: (i) immunocompetent children, (ii) cervicofacial lymphadenitis and (iii) sufficiently detailed description of diagnostic criteria including at least number of individuals per treatment modality and outcome reported according to treatment modality. Only publications in English, French, German or Spanish were reviewed. The following variables were extracted from the included studies: year of study, country, number of patients, gender, mean or median age of patients, inclusion criteria (positive NTM culture and/or positive PCR and/or lymph node histology suggestive of NTM and/or positive skin test and/or clinical diagnosis), location of lymphadenitis, progression of disease (firm or fluctuant swelling, skin changes or fistula formation) culture result, type of intervention, complications (facial nerve damage, fistula formation, wound infection or scar formation), need for additional surgical intervention, all adverse events, number of cases receiving anti-mycobacterial antibiotics in addition to surgery (before or after), number of cured patients and time to resolution.

### Statistical analysis

A database was created containing a dataset for each participant from the studies included in this review comprising a study identifier, the treatment used and treatment outcome. Generalised linear mixed model regressions for binary data were used to compare different treatment types.<sup>23,24</sup> The outcome variable was case cured (yes/no) and the predictor was the treatment type. The study identifier was included in the model as a random effect. For multiple comparisons the Dunnett-Hsu adjustment was used. PROC GLIMMIX with the quadrature methods was used for the analyses (SAS version 9.3, 2002-2010, SAS Institute Inc., Cary, NC, USA). For each included publication the level of evidence was determined using the Oxford Center for Evidence-based Medicine grading system.<sup>25</sup> Risk of bias was evaluated for RCTs using the risk of bias tool by the Cochrane Collaboration.<sup>26</sup>

### Results

The results of the search and selection process are summarised in (Fig. 1). A total of 60 publications were included in the review, comprising three randomised controlled trials (RCTs), four prospective cohort studies, 38 retrospective cohort studies and 15 case reports. The risk of bias in the RCTs is summarised in Table 1.

## Epidemiology, clinical manifestations and microbiology

The 60 publications reporting on the management NTM cervicofacial lymphadenitis included a total of 1951 children with a mean age of 3.4 years. The clinical characteristics of these children are summarised in (Table 2). The most prevalent site of disease was the submandibular/

## **ARTICLE IN PRESS**

#### Treatment of NTM lymphadenitis in children

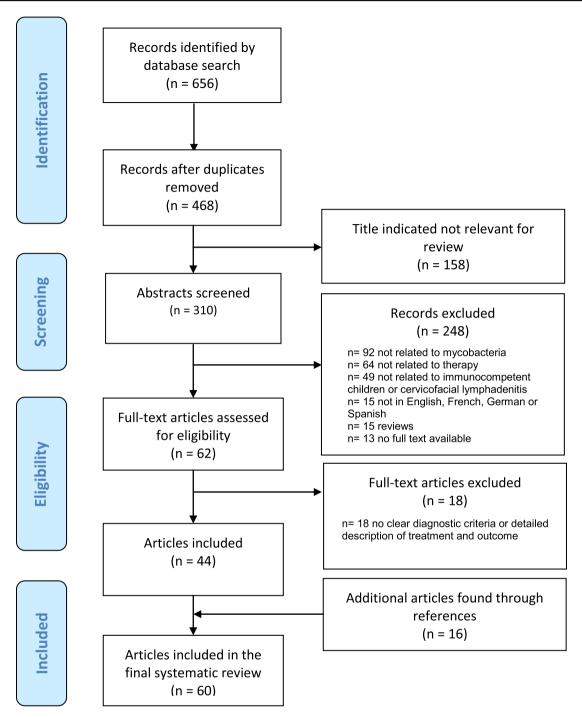

Figure 1 Flow diagram of selection of articles included in the review.

submental region followed by the cervical and the preauricular/parotid regions. Only 7% of cases showed multiple affected lymph node regions, and only 2% bilateral lymphadenitis. In 29% of the patients skin discoloration or fistula formation was reported. In 18% swelling of the lymph node was reported as firm or fluctuant without other changes. In 64% (n = 1247) the diagnosis of NTM disease was microbiologically confirmed by culture or PCR (Tables 2 and 3). In the remaining cases different combinations of clinical presentation, histopathology (acid-fast bacilli and/or granulomatous inflammation with or without caseous necrosis) and skin test results were used to support the diagnosis (Table 2).

A total of 578 (30%) children had previously failed treatment with antibiotics that have no activity against NTM for presumed pyogenic bacterial lymphadenitis before the diagnosis of NTM lymphadenitis was established. The interval between onset of clinical symptoms and diagnosis varied from 1 to 30 weeks.

In 1274 children the causative NTM species/complex was documented, with *Mycobacterium avium* being the most frequently identified species (34%) (Table 2).

ARTICLE IN PRESS

P. Zimmermann et al.

trials.	Table 1         Risk of bias summary: Review authors' judgements for each risk of bias measure for included randomised controlled trials.								
	Selection bias Random sequence generation, allocation of concealment	Performance bias Blinding of participants and personnel	Detection bias Blinding of outcome assessment	Attrition bias Incomplete outcome data	Reporting bias Selective reporting				
Lindeboom 2007 <sup>27</sup>	+	-	_	+	+				
Lindeboom 2011 <sup>18</sup>	+	-	-	+	+				
Lindeboom 2012 <sup>28</sup>	+	-	-	+	+				

 Table 1
 Risk of bias summary: Review authors' judgements for each risk of bias measure for included randomised controlled

Notably, many studies did not differentiate between *M. avium, Mycobacterium intracellulare* and *Mycobacterium scrofulaceum*, but reported the causative organism as 'Mycobacterium avium-intracellulare (MAC)-complex' or 'Mycobacterium avium-intracellulare-scrofulaceum (MAIS)-complex'. *M. avium*, MAC- and MAIS-complex combined

Table 2Demographic and clinical characteristics of the1951 children with non-tuberculous mycobacterial lymphadenitis in the publications included in this review.

Characteristic	Number of
	patients (%)
Gender	
Female	1018 (52)
Male	726 (37)
Not specified	207 (11)
Location	
Submandibular or submental	926 (48)
Cervical	609 (31)
Preauricular/parotid	269 (14)
Cervicofacial not further specified	63 (3)
Other cervicofacial <sup>a</sup>	34 (2)
Other <sup>b</sup>	19 (1)
Not specified	144 (7)
More than one location	131 (7)
Bilateral	35 (2)
Local findings	
Detailed local findings not specified	1037 (53)
Additional skin changes or fistula	567 (29)
formation	
Painless, firm or fluctuant swelling	347 (18)
without other changes	
Diagnostic criteria	
Culture and/or PCR	1204 (62)
Clinical symptoms plus typical histology	290 (15)
plus positive skin test	
Clinical symptoms plus typical histology	210 (11)
Clinical symptoms or typical histology	158 (8)
or positive skin test	
Clinical symptoms plus positive skin test	69 (4)
Clinical symptoms	20 (1)
<sup>a</sup> Equaradaviaular Ebuccal 2 retranhammen	1. 2 in familie de

<sup>a</sup> 5 supraclavicular, 5 buccal, 3 retropharyngeal, 2 infraclavicular, 2 retroauricular and 2 occipital.

<sup>b</sup> 13 axillary, 14 inguinal, 6 limb and 1 mediastinal.

accounted for more than two thirds of cases (68%). The next most frequent NTM species was *Mycobacterium hae-mophilum*, which accounted for 6% of cases. Of note, all cases of *M. haemophilum* cervicofacial lymphadenitis were identified in two countries only (the Netherlands and Israel).

### Treatment options for NTM lymphadenitis

By far the most commonly reported treatment was surgery. Fewer than 20% of patients were treated with either antimycobacterial antibiotics or observed without intervention (Table 4).

Table 3	Causative	Mycobacterium	species	in	the	cases
included in	n this revie	w.				

Mycobacterium species	Number of cases (%)
M. avium	432 (34)
MAI-complex <sup>a</sup>	370 (29)
MAIS-complex <sup>b</sup>	161 (13)
M. haemophilum	77 (6)
M. malmoense	42 (3)
M. kansasii	26 (2)
M. scrofulaceum	24 (2)
M. chelonae	9 (<1)
M. fortutium	9 (<1)
M. intracellulare	6
M. xenopi	3
M. simiae	3
M. celatum	2
M. interjectum	2
M. marinum	2
M. gordonae	1
M. lentiflavum	1
M. heidelbergense	1
M. bohemicum	1
Non-tuberculous mycobacterium, not further specified	102 (8)
Total	1274 (100

 <sup>a</sup> MAI-complex = Mycobacterium-avium-intracellulare complex.
 <sup>b</sup> MAIS-complex = Mycobacterium-avium-intracellulare-scrofulaceum complex.

#### Treatment of NTM lymphadenitis in children

Table 4 Summary Of	treatmen	it approaches			m-tubercut	Jus mycoba	acteriat tym	phademicis.
Treatment modality	Number of studies	Number of patients (% of total)	Pooled cure rate % (95% CI) <sup>b</sup>	Facial nerve palsy (%) <sup>c</sup>	Fistula formation (%) <sup>c</sup>	Wound infection (%) <sup>c</sup>	Scar formation (%) <sup>c</sup>	Additional surgical intervention (%) <sup>c</sup>
Complete excision	43	1077 (55)	88.5 (86.5–90.3) <sup>1</sup>	105 (10)	24 (2)	17 (2)	15 (2)	81 (8)
Incomplete excision	4	15 (<1)	100 (84.8-100)	1 (7)	4 (27)	0	1 (7)	0
Curettage	10	121 (6)	61.2 (52.3–69.5) <sup>3</sup>	0	20 (19)	0	0	22 (18)
Incision and drainage	24	246 (13)	34.2 (28.4-40.2) <sup>2</sup>	1 (0.4)	68 (28)	2 (1)	14 (6)	48 (20)
Fine-needle aspiration	6	32 (2)	37.5 (22.4–54.8) <sup>4</sup>	0	7 (29)	1 (4)	0	9 (28)
Other surgery or combination of surgeries	11	87 (5)	47.1 (36.9–57.6)	0	0	0	0	85 (98)
Anti-mycobacterial Antibiotics	19	171 (9)	67.8 (60.6–74.5) 5	0	7 (4)	0	9 (5)	53 (31)
No intervention	9	157 (8)	89.8 (84.4–93.8)	0	91 (60)	0	3 (2)	5 (3)

Table 4Summary of treatment approaches and outcomes of children with non-tuberculous mycobacterial lymphadenitis.<sup>a</sup>

<sup>a</sup> Of note, this summary of cure rates does not account for potential methodological differences between studies.

<sup>b</sup> The outcome was not reported in a number of patients and were therefore not included in this calculation: <sup>1</sup> 41 patients, <sup>2</sup> 57 patients, <sup>3</sup> 16 patients, <sup>4</sup> 8 patients, <sup>5</sup> 2 patients.

<sup>c</sup> Of patients with the same treatment.

## Surgical interventions: treatment outcomes and adverse effects

Complete excision of the affected lymph nodes was reported in 43 studies including 1077 children. This intervention was associated with a pooled cure rate of 88.5% (95% CI; 86.5–90.3%) (Table 4). The predominant complication was facial nerve palsy in 105 (10%) children, of which 82 were transient. One RCT comparing complete excision with anti-mycobacterial antibiotics in 100 children reported a 96% cure rate for those with complete excision.<sup>27</sup> A total of 7 patients (14%) had facial nerve weakness, which was permanent in one patient.<sup>27</sup> Another RCT comparing complete excision with curettage in 50 children with advanced disease (defined as fluctuation of the lymph node and discoloration of the skin) showed that patients with complete excision had a mean healing time of 3.6 weeks.<sup>28</sup> In this study 4 patients (16%) had self-limiting facial nerve weakness.<sup>28</sup>

Incision and drainage was the next most common surgical intervention, reported in 24 studies and associated with a pooled cure rate of 34.2% (95% Cl; 28.4–40.2%). This intervention was associated with a high recurrence rate (89%),<sup>29,30</sup> fistula formation (28%) and poor cosmetic results.<sup>31</sup>

Curettage, reported in 10 publications, showed a pooled cure rate of 61.2% (95% CI; 52.3-69.5%). In the RCT comparing curettage with complete excision, the mean time to healing was 11.4 weeks and 9 patients (36%) had recurrent swelling 3-4 weeks after the intervention.<sup>28</sup>

Fine-needle aspiration was reported in 6 publications including 32 patients and showed a pooled cure rate of 37.5% (95% CI; 22.4–54.8).

Incomplete excision was reported in 15 patients, from only four publications, with a pooled cure rate of 100% (95% CI; 84.8–100%). In one of these reports persistence of skin sinuses for several months was reported in 4 of 5 cases, despite additional post-operative treatment with anti-mycobacterial antibiotics.  $^{17}\,$ 

# Anti-mycobacterial antibiotics: treatment outcomes and adverse effects

There were 19 publications including 171 children with NTM cervicofacial lymphadenitis treated with antimycobacterial antibiotics with a pooled cure rate of 67.8% (95% CI; 60.6-74.5%). In the RCT comparing antimycobacterial antibiotics with complete excision, a 66% cure rate was reported in those receiving clarithromycin and rifabutin for at least 12 weeks.<sup>27</sup> A total of 4 patients (8%) had to stop antibiotics as a result of adverse effects and were classified as 'treatment failures'.<sup>27</sup> Another RCT in 50 children, comparing anti-mycobacterial antibiotics with no intervention in patients with advanced disease (defined as fluctuation of the lymph node and discoloration of the skin) showed that patients treated with clarithromycin and rifabutin for 12 weeks had a 100% cure rate with a mean healing time of 36 weeks.<sup>18</sup> In this study none of the patients had to stop antibiotics.<sup>18</sup>

In the remaining studies included, clarithromycin was the most commonly used anti-mycobacterial treatment. Typically clarithromycin was used in combination with rifampicin, rifabutin or ethambutol, and macrolide monotherapy was reported in 10%. Patients received different doses in the various studies (for example clarithromycin dose varying between 15 mg/kg and 30 mg/kg), and in some reports multiple different treatment regimens were used, often without doses being stated.<sup>12,32</sup> Treatment duration also varied widely between different reports (from 1 week to 52 weeks),<sup>12,19</sup> and in some instances even within the same report.<sup>12,32,33</sup> This heterogeneity precluded further analyses comparing different anti-mycobacterial treatment regimens.

Adverse events were reported on in 116 (67.8%) of patients treated with anti-mycobacterial antibiotics but led to a change in management in only 5 (2.9%) of the patients.<sup>12,15</sup> Almost all adverse events were reported in patients treated with clarithromycin and rifabutin. The most common adverse events reported were reversible tooth discoloration in 29 (25%) patients, followed by fever in 27 (23.2%) and fatigue in 24 (20.7%) patients.<sup>16–19,27</sup> Other, less commonly reported adverse events included abdominal pain, abnormal stools, headache, elevated liver enzymes, neutropenia, allergic rash, vomiting and skin discoloration. None of the adverse events were reported as severe or life-threatening.

## Combination of surgery and anti-mycobacterial antibiotics

Of the 1574 patients with surgery, 289 (18%) received antimycobacterial antibiotics before surgical intervention and 313 (20%) post-operatively. Macrolide monotherapy was used in 37%, combination therapy (most commonly with rifampicin or ethambutol) in 28% and in 36% the antimycobacterial antibiotics used were not specified. The majority of studies only listed the total number of patients additionally treated with anti-mycobacterial antibiotics and did not report further details, including outcome in this group, which precluded further analyses.

#### Observation without intervention

There were nine studies including 156 children with NTM lymphadenitis who were observed without intervention. Spontaneous resolution occurred in 89.9% (95% CI 84.4–93.9%). The RCT comparing no intervention with anti-mycobacterial antibiotics (see above) reported a 100% cure rate with a mean time to resolution of 40 weeks for those with no intervention.<sup>18</sup> In an observational study from Israel including 92 children without intervention, complete resolution occurred in 71% of the children within 6 months, and in all remaining cases within 9–12 months.<sup>7</sup>

## Comparison of cure rates with different treatment modalities

To compare different treatment modalities generalised linear mixed model regressions were used, which included the study number as a random effect. The adjusted mean cure rate was 98% (95% CI 97.0-99.5%) for complete excision, 73.1% (95% CI 49.6-88.3%) for antimycobacterial antibiotics, and 70.4% (95% CI 49.6-88.3%) for 'no intervention' (Table 5). When all the treatment modalities were included in the model only complete excision had a significantly higher probability of cure than no intervention (odds ratio 33.3; 95% CI 10.79–102.92; p < 0.0001) (Table 5). When the model was reduced to three treatment modalities (complete excision, anti-mycobacterial antibiotics and no intervention) compared with 'no intervention' the odds ratios for cure were 15.4 (95% CI 5.6-42.6: p < 0.0001) for complete excision and 1.1 (95% CI 0.4-3.2; p = 0.9748) for anti-mycobacterial antibiotics.

### Discussion

The current evidence for the optimal management of NTM cervicofacial lymphadenitis is limited, as there are only three RCTs, including a total of 200 patients.<sup>18,27,28</sup> All three RCTs were done in the same centre in the Netherlands, which may limit the generalisability of the results. Ours is the first systematic literature review and meta-analysis of the treatment of NTM cervicofacial lymphadenitis, and includes data from almost 2000 children.

Complete excision was the most frequently reported treatment option. This intervention was associated with the highest cure rates when compared to other treatment options. Other advantages of complete excision include the opportunity to obtain samples for histological analysis and microbiological confirmation, and faster cure compared with prolonged anti-mycobacterial antibiotics or spontaneous resolution. This strategy also reduces the risk of misdiagnosing an alternative aetiology such as tuberculosis, lymphoma and other malignancies. However, the results show that surgery is associated with a substantial risk of

**Table 5** Odds ratios for cure and adjusted mean cure rates in function of different treatment modalities compared with 'no intervention' using a generalised linear mixed model for binomial data. The study number was included as a random effect. The p-value is corrected for multiple comparisons using the Dunnett–Hsu adjustment.

Intervention	Odds ratio for cure	95% CI for odds ratio	Adjusted mean cure rates %	95% CI for adjusted mean cure rates	p-value
Complete excision	33.32	10.79-102.92	98.7	97.0–99.5	<0.0001
Incomplete excision <sup>a</sup>	7.43	0.32-170.21	94.6	46.6-99.2	0.66
Curettage	3.04	0.79-11.71	87.9	70.3-96.7	0.41
Incision and drainage	0.26	0.08-0.86	38.3	19.0-62.1	0.13
Fine-needle aspiration	0.21	0.01-0.30	9.8	1.9-38.4	0.01
Other surgery or combination	0.49	0.13-1.87	54.1	27.5-78.5	0.81
Anti-mycobacterial antibiotics	1.14	0.35-3.72	73.2	49.6-88.3	0.99
No intervention (comparator)	-	1.0	70.4	40.4-89.3	-

<sup>a</sup> For incomplete excision, there were no cases with no cure reported in the included studies prohibiting calculation of the odds ratio; therefore one case was artificially set to 'not cured' to allow calculation.

#### Treatment of NTM lymphadenitis in children

facial nerve damage, which was reported to be permanent in a small proportion of cases. The risk for facial nerve damage in an individual patient depends on the proximity of the involved lymph node to the facial nerve (i.e. highest risk with involvement of preauricular lymph nodes) and the experience and skill of the surgical team. Complete excision is therefore most likely successful in the early stage of disease when the infection has not extended to the surrounding tissue. However, patients frequently present with more advanced stages of disease, which may preclude complete excision.

Importantly, we found that pooled cure rates for different treatment modalities overestimated the effectiveness of incomplete excision, fine-needle aspiration and no intervention. The use of a generalised linear mixed model resulted in more reliable estimates of adjusted mean cure rates. The difference between pooled cure rates and adjusted mean cure rates occurs as a result of confounding factors in individual studies being eliminated by a random effects model in the latter. Incomplete excision for example was somewhat surprisingly associated with high pooled cure rates. However, this finding is based on few cases, and despite the high odds ratio for cure, statistically this intervention was not significantly better than no intervention. All other surgical treatment modalities, including incision and drainage, curettage and fineneedle aspiration, were associated with considerably lower cure rates. In particular, fine-needle aspiration was associated with a statistically significantly lower cure rate compared with no intervention, suggesting that this intervention should be avoided. Moreover, all three interventions were associated with a significant risk of fistula formation.

In the studies that investigated anti-mycobacterial antibiotics without surgery, the cure rate was significantly lower than with complete surgical excision, and statistically not better than no intervention. However, the true effectiveness of this treatment modality may be underestimated as a result of the considerable heterogeneity regarding anti-mycobacterial antibiotic combinations and treatment durations between different studies (and in many instances within the same study). Only two studies were prospective and included more than 10 patients receiving the same anti-mycobacterial treatment (clarithromycin and rifabutin).

This drug combination was generally well tolerated with predominately minor adverse effects, including transient tooth discoloration. Although the safety of short-term use of clarithromycin is supported by numerous studies, safety data regarding long-term use are lacking.<sup>34</sup> Similarly, only very limited safety data exist with regard to the use of rifabutin in the paediatric setting, primarily because rifabutin is rarely used for infections other than NTM disease. Data from comparatively large adult trials and post-marketing surveillance suggest that fewer than 5% of patients treated with rifabutin experience adverse events, the majority of which are minor (mainly gastrointestinal symptoms); moderate to severe side effects, including uveitis (which affects fewer than 0.01% of patients) and neutropenia, are relatively rare.<sup>35</sup>

The choice of anti-mycobacterial treatment is mainly based on experience in treating NTM infection in

immunocompromised, predominately adult patients and on *in vitro* data. Most NTM species are resistant *in vitro* to first-line drugs used for treatment of *Mycobacterium tuberculosis*, including isoniazid and pyrazinamide.<sup>8,11,36</sup> Unfortunately, with the exception of macrolides,<sup>37</sup> *in vitro* susceptibility test results do not correlate well with the *in vivo* response, especially in *M. avium* infection.<sup>38</sup> Notably, successful treatment with antimycobacterial antibiotics has been reported in several patients despite *in vitro* resistance to the drugs they were receiving.<sup>18</sup>

The benefit of pre- or post-operative administration of anti-mycobacterial antibiotics in conjunction with surgical excision remains uncertain. Among the cases included in this review, approximately one fifth of the patients received anti-mycobacterial antibiotics in addition to surgery. However, in the majority of studies, treatment outcome for those treated with surgery alone and those who additionally received anti-mycobacterial treatment was not reported separately, and therefore the influence of additional anti-mycobacterial antibiotics cannot be quantified.

The smallest proportion of reports included in this review described children with no intervention, a high proportion of which had a favourable outcome with spontaneous resolution of disease within 6-12 months. In comparison to treatment with anti-mycobacterial antibiotics there was no statistically significant difference with regards to cure rate. However, in the two largest studies of children observed without intervention, approximately one third of the cases had NTM lymphadenitis causes by M. haemophilum, which is thought to have lower pathogenicity than M. avium.<sup>7,18</sup> Notably, it has previously been highlighted that in many of those studies, fine-needle aspiration was done to confirm the diagnosis, and that this intervention may have aided the healing process.<sup>22</sup> However, data from this meta-analysis suggest that fine-needle aspiration by itself is associated with very low cure rates.

Finally, it has to be considered that the proportion of children with NTM lymphadenitis who never seek medical attention is unknown. In a Swedish study of asymptomatic children, 30% reacted to *M. avium* sensitin skin testing, suggesting that a substantial proportion of NTM infections are asymptomatic and consequently may never present to healthcare services.<sup>39</sup> This appears particularly likely if the lymph node enlargement is not severe enough to be disturbing or if the infection is resolving spontaneously. The potential for spontaneous resolution of NTM cervicofacial lymphadenitis may therefore be underestimated, and in clinical practice physicians and surgeons may primarily be dealing with children at the severe end of the spectrum of NTM lymphadenitis.

The main limitation of this meta-analysis lies in the significant heterogeneity of the studies included in the analyses, particularly in the studies investigating antimycobacterial antibiotics. In addition, the fact that in the majority of publications treatment assignment was not randomised results in an inherent risk of selection bias. Furthermore, several studies also included a proportion of children without culture- or PCR confirmation, and did not report outcomes separately according to culture/PCR results.

In summary, the current evidence to guide the optimal treatment of NTM lymphadenitis is limited. Current evidence suggests that complete excision is the best treatment option for NTM cervicofacial lymphadenitis: however, this treatment modality also has the highest risk of adverse events, including facial palsy. Large, well-designed RCTs directly comparing the three main treatment modalities complete excision, anti-mycobacterial antibiotics and no intervention – are lacking. Furthermore, better diagnostic tests for NTM are needed to enable studies without the need for a surgical intervention to obtain specimens. Until further evidence is available, treatment options should be carefully considered on an individual patient basis weighing potential risks against benefits. Factors that have to be taken into account include the certainty of the diagnosis, the location and extent of the disease, the experience and skill of the surgical team and the patient's/parent's attitude to the final physical appearance and time to resolution.

## Conflict of interest

None declared.

The following references can be found in the supplementary data associated with this paper

40-78.

### Acknowledgement

We thank Dr. Leticia Grize from the Biostatistics Unit of the Department of Epidemiology and Public Health at the Swiss Tropical and Public Health Institute in Basel for performing all statistical analysis. NR was supported by grants from the University of Basel (DMS2219) and the Rozalia Foundation. MT was supported by a UK National Institute for Health Research (NIHR) Clinical Lectureship, the NIHR Respiratory Biomedical Research Unit Southampton, and a grant provided by the UK Technology Strategy Board (29617-219153).

## Appendix A. Supplementary data

Supplementary data related to this article can be found online at http://dx.doi.org/10.1016/j.jinf.2015.02.010.

### References

- Tebruegge M, Curtis N. Mycobacterium species, non-tuberculosis. In: Long SS, Pickering L, Prober CG, editors. *Principles and practice of pediatric infectious diseases*, vol. 4. New York: Elsevier; 2012. p. 786–92.
- van Ingen J. Diagnosis of nontuberculous mycobacterial infections. Semin Respir Crit Care Med Feb 2013;34(1):103-9.
- Blyth CC, Best EJ, Jones CA, Nourse C, Goldwater PN, Daley AJ, et al. Nontuberculous mycobacterial infection in children: a prospective national study. *Pediatr Infect Dis J* Sep 2009;28(9):801–5.
- Haverkamp MH, Arend SM, Lindeboom JA, Hartwig NG, van Dissel JT. Nontuberculous mycobacterial infection in children:

a 2-year prospective surveillance study in the Netherlands. *Clin Infect Dis* Aug 15 2004;**39**(4):450–6.

- Reuss AM, Wiese-Posselt M, Weissmann B, Siedler A, Zuschneid I, An der Heiden M, et al. Incidence rate of nontuberculous mycobacterial disease in immunocompetent children: a prospective nationwide surveillance study in Germany. *Pediatr Infect Dis J* Jul 2009;28(7):642–4.
- 6. Thegerstrom J, Romanus V, Friman V, Brudin L, Haemig PD, Olsen B. Mycobacterium avium lymphadenopathy among children, Sweden. *Emerg Infect Dis* Apr 2008;14(4):661–3.
- Zeharia A, Eidlitz-Markus T, Haimi-Cohen Y, Samra Z, Kaufman L, Amir J. Management of nontuberculous mycobacteria-induced cervical lymphadenitis with observation alone. *Pediatr Infect Dis J* 2008;27:920–2 [PMID: 18787500].
- Wolinsky E. Mycobacterial lymphadenitis in children: a prospective study of 105 nontuberculous cases with long-term follow-up. *Clin Infect Dis* 1995;20:954–63 [PMID: 7795100].
- Maltezou HC, Spyridis P, Kafetzis DA. Nontuberculous mycobacterial lymphadenitis in children. *Pediatr Infect Dis J* Nov 1999;18(11):968–70.
- Saggese D, Compadretti GC, Burnelli R. Nontuberculous mycobacterial adenitis in children: diagnostic and therapeutic management. Am J Otolaryngol Mar-Apr 2003;24(2):79–84.
- Schaad UB, Votteler TP, McCracken GH, Nelson JD. Management of atypical mycobacterial lymphadenitis in childhood: a review based on 380 cases. J Pediatr 1979;95:356–60 [PMID: 469659].
- Luong A, McClay JE, Jafri HS, Brown O. Antibiotic therapy for nontuberculous mycobacterial cervicofacial lymphadenitis. *Laryngoscope* 2005;115:1746–51 [PMID: 16222188].
- Lindeboom JA, de Lange J, van den Akker HP. Clarithromycin as a single-modality treatment in mycobacterial aviumintracellular infections. Oral Surg Oral Med Oral Pathol Oral Radiol Endod 1999;87:50–4 [PMID: 9927080].
- Hebestreit A, Pistner H, Marx A, Schuster V, Bartels H. Successful treatment of cervical lymphadenitis caused by mycobacteria other than tuberculosis with rifabutin, clarithromycin and protionamide. *Monatsschr Kinderheilkd* 1998;146:669–72.
- Makhani S, Postlethwaite KR, Renny NM, Kerawala CJ, Carton AT. Atypical cervico-facial mycobacterial infections in childhood. Br J Oral Maxillofac Surg 1998;36:119–22 [PMID: 9643597].
- Losurdo G, Castagnola E, Cristina E, Tasso L, Toma P, Buffa P, et al. Cervical lymphadenitis caused by nontuberculous mycobacteria in immunocompetent children: clinical and therapeutic experience. *Head Neck May* 1998;20(3):245–9.
- 17. Berger C, Pfyffer GE, Nadal D. Treatment of nontuberculous mycobacterial lymphadenitis with clarithromycin plus rifabutin. *J Pediatr* Mar 1996;128(3):383–6.
- Lindeboom JA. Conservative wait-and-see therapy versus antibiotic treatment for nontuberculous mycobacterial cervicofacial lymphadenitis in children. *Clin Infect Dis* 2011;52: 180–4 [PMID: 21288841].
- Harris RL, Modayil P, Adam J, Sharland M, Heath P, Planche T, et al. Cervicofacial nontuberculous mycobacterium lymphadenitis in children: is surgery always necessary? *Int J Pediatr Otorhinolaryngol* 2009;**73**:1297–301 [PMID: 19586666].
- Daley AJ. Non-tuberculous mycobacterial cervical lymphadenopathy. J Paediatr Child Health Feb 2001;37(1):78–80.
- Bruijnesteijn Van Coppenraet ES, Lindeboom JA, Prins JM, Peeters MF, Claas EC, Kuijper EJ. Real-time PCR assay using fine-needle aspirates and tissue biopsy specimens for rapid diagnosis of mycobacterial lymphadenitis in children. J Clin Microbiol Jun 2004;42(6):2644–50.
- Starke JR. Commentary: The natural history of nontuberculous mycobacterial cervical adenitis. *Pediatr Infect Dis J* Oct 2008;27(10):923–4.

#### Treatment of NTM lymphadenitis in children

- Berlin JA, Santanna J, Schmid CH, Szczech LA, Feldman HI. Individual patient- versus group-level data meta-regressions for the investigation of treatment effect modifiers: ecological bias rears its ugly head. *Stat Med* 2002;21:371–87 [PMID: 11813224].
- 24. Hasselblad V. Meta-analysis of multitreatment studies. *Med Decis Making* 1998;18:37–43.
- Phillips B, Ball C, Sackett D, Badenoch D, Straus S, Haynes B, et al. Oxford centre for evidence-based medicine – levels of evidence. 2009 http://www.cebm.net/index.aspx?o=1025.
- 26. Higgins JP, Altman DG, Gotzsche PC, Jüni P, Moher D, Oxman AD, et al. The Cochrane Collaboration's tool for assessing risk of bias in randomised trials. *Br Med J* 2011;343:d5928.
- 27. Lindeboom JA, Kuijper EJ, Bruijnesteijn van Coppenraet ES, Lindeboom R, Prins JM. Surgical excision versus antibiotic treatment for nontuberculous mycobacterial cervicofacial lymphadenitis in children: a multicenter, randomized, controlled trial. *Clin Infect Dis* Apr 15 2007;44(8):1057–64.
- Lindeboom JAH. Surgical treatment for nontuberculous mycobacterial (NTM) cervicofacial lymphadenitis in children. J Oral Maxillofac Surg 2012;70:345–8 [PMID: 21741739].
- Flint D, Mahadevan M, Barber C, Grayson D, Small R. Cervical lymphadenitis due to non-tuberculous mycobacteria: surgical treatment and review. *Int J Pediatr Otorhinolaryngol* 2000; 53:187–94 [PMID: 10930634].
- Panesar J, Higgins K, Daya H, Forte V, Allen U. Nontuberculous mycobacterial cervical adenitis: a ten-year retrospective review. *Laryngoscope* 2003;113:149-54 [PMID: 12514400].
- Suskind DL, Handler SD, Tom LW, Potsic WP, Wetmore RF. Nontuberculous mycobacterial cervical adenitis. *Clin Pediatr* Jul 1997;36(7):403–9.
- Mendez Echevarria A, Baquero Artigao F, Garcia Miguel MJ, Romero Gomez MP, Alves Ferreira F, Del Castillo Martin F. Nontuberculous mycobacterial lymphadenitis. *An Pediatr* (*Barc*) Mar 2007;66(3):254–9.
- Hazra R, Robson CD, Perez-Atayde AR, Husson RN. Lymphadenitis due to nontuberculous mycobacteria in children: presentation and response to therapy. *Clin Infect Dis* 1999;28:123–9 [PMID: 10028082].
- Craft JC, Siepman N. Overview of the safety profile of clarithromycin suspension in pediatric patients. *Pediatr Infect Dis J* 1993;12:142–7 [PMID: 8295816].
- Mofenson LM. Rifabutin. Pediatr Infect Dis J Jan 1998;17(1): 71-2.
- White MP, Bangash H, Goel KM, Jenkins PA. Non-tuberculous mycobacterial lymphadenitis. Arch Dis Child 1986;61: 368–71 [PMID: 3707188].
- Brown-Elliott BA, Griffith DE, Wallace Jr RJ. Newly described or emerging human species of nontuberculous mycobacteria. *Infect Dis Clin North Am* Mar 2002;16(1):187–220.
- Woodley CL, Kilburn JO. In vitro susceptibility of Mycobacterium avium complex and Mycobacterium tuberculosis strains to a spiro-piperidyl rifamycin. *Am Rev Respir Dis* 1982;126: 586-7 [PMID: 6289711].
- Larsson LO, Bentzon MW, Lind A, Magnusson M, Sandegråd G, Skoogh BE, et al. Sensitivity to sensitins and tuberculin in Swedish children. Part 5: a study of school children in an inland rural area. *Tuber Lung Dis* 1993;74:371–6 [PMID: 8136489].
- Iversen RH, Illum P. Cervicofacial nontuberculous mycobacterial lymphadenitis in children. Dan Med J Jan 2012;59(1): A4349.
- Scott CA, Atkinson SH, Sodha A, Tate C, Sadiq J, Lakhoo K, et al. Management of lymphadenitis due to non-tuberculous mycobacterial infection in children. *Pediatr Surg Int* 2012; 28:461–6 [PMID: 22438045].
- 42. Claesson G, Bennet R, Eriksson M, Petrini B. Nerve dysfunction following surgical treatment of cervical non-tuberculous

mycobacterial lymphadenitis in children. *Acta Paediatr* 2011;**100**:299–302 [PMID: 20874782].

- 43. Pham-Huy A, Robinson JL, Tapiero B, Bernard C, Daniel S, Dobson S, et al. Current trends in nontuberculous mycobacteria infections in Canadian children: a pediatric investigators collaborative network on infections in Canada (PICNIC) study. *Paediatr Child Health* May 2010;15(5):276–82.
- 44. Wei JL, Bond J, Sykes KJ, Selvarangan R, Jackson MA. Treatment outcomes for nontuberculous mycobacterial cervicofacial lymphadenitis in children based on the type of surgical intervention. *Otolaryngol Head Neck Surg* 2008;**138**:566–71 [PMID: 18439459].
- McCrossin C, Mailman T. First Canadian reports of cervical adenitis due to mycobacterium malmoense and a 10-year review of nontuberculous mycobacterial adenitis. *Can J Infect Dis Med Microbiol* 2006;17:123–7 [PMID: 18418488].
- 46. Coulter JB, Lloyd DA, Jones M, Cooper JC, McCormick MS, Clarke RW, et al. Nontuberculous mycobacterial adenitis: effectiveness of chemotherapy following incomplete excision. Acta Paediatr Feb 2006;95(2):182–8.
- Mandell DL, Wald ER, Michaels MG, Dohar JE. Management of nontuberculous mycobacterial cervical lymphadenitis. Arch Otolaryngol Head Neck Surg 2003;129:341–4 [PMID: 12622546].
- Danielides V, Patrikakos G, Moerman M, Bonte K, Dhooge C, Vermeersch H. Diagnosis, management and surgical treatment of non-tuberculous mycobacterial head and neck infection in children. ORL J Otorhinolaryngol Relat Spec 2002;64: 284–9 [PMID: 12232477].
- Mushtaq I, Martin HCO. Atypical mycobacterial disease in children: a personal series. *Pediatr Surg Int* 2002;18:707–11 [PMID: 12598970].
- Rahal A, Abela A, Arcand PH, Quintal MC, Lebel MH, Tapiero BF. Nontuberculous mycobacterial adenitis of the head and neck in children: experience from a tertiary care pediatric center. *Laryngoscope* 2001;111:1791–6 [PMID: 11801947].
- Tunkel DE. Surgery for cervicofacial nontuberculous mycobacterial adenitis in children: an update. Arch Otolaryngol Head Neck Surg Oct 1999;125(10):1109–13.
- Benson-Mitchell R, Buchanan G. Cervical lymphadenopathy secondary to atypical mycobacteria in children. J Laryngol Otol 1996;110:48–51 [PMID: 8745781].
- Wright JE. Non-tuberculous mycobacterial lymphadenitis. Aust N Z J Surg Apr 1996;66(4):225–8.
- Tunkel DE, Romaneschi KB. Surgical treatment of cervicofacial nontuberculous mycobacterial adenitis in children. *Laryn*goscope 1995;105:1024–8 [PMID: 7564828].
- Stewart MG, Starke JR, Coker NJ. Nontuberculous mycobacterial infections of the head and neck. Arch Otolaryngol Head Neck Surg 1994;120:873–6 [PMID: 8049052].
- Dhooge I, Dhooge C, De Baets F, Van Cauwenberge P. Diagnostic and therapeutic management of atypical mycobacterial infections in children. *Eur Arch Otorhinolaryngol* 1993; 250:387–91 [PMID: 8286102].
- 57. Sigalet D, Lees G, Fanning A. Atypical tuberculosis in the pediatric patient: implications for the pediatric surgeon. J Pediatr Surg Nov 1992;27(11):1381–4.
- Kennedy TL. Curettage of nontuberculous mycobacterial cervical lymphadenitis. Arch Otolaryngol Head Neck Surg Jul 1992;118(7):759–62.
- Alessi DP, Dudley JP. Atypical mycobacteria-induced cervical adenitis. treatment by needle aspiration. Arch Otolaryngol Head Neck Surg 1988;114:664–6 [PMID: 3365339].
- Gill MJ, Fanning EA, Chomyc S. Childhood lymphadenitis in a harsh northern climate due to atypical mycobacteria. Scand J Infect Dis 1987;19:77–83 [PMID: 3563428].
- Taha AM, Davidson PT, Bailey WC. Surgical treatment of atypical mycobacterial lymphadenitis in children. *Pediatr Infect Dis* 1985;4:664–7 [PMID: 4080582].

## **ARTICLE IN PRESS**

- Margileth AM, Chandra R, Altman RP. Chronic lymphadenopathy due to mycobacterial infection. Clinical features, diagnosis, histopathology, and management. Am J Dis Child 1984;138:917–22 [PMID: 6475852].
- Olson NR. Nontuberculous mycobacterial infections of the face and neck – practical considerations. *Laryngoscope* Oct 1981;91(10):1714–26.
- **64.** Sanz Santaeufemia FJ, Ramos Amador JT, Giangaspro E, Sanchez Granados JM, Palenque E, Gonzalez Tome MI. Usefulness of chemotherapy associated with surgery in the management of nontuberculous mycobacterial adenitis. *An Pediatr (Barc)* Mar 2005;**62**(3):280–5.
- **65.** Salyer KE, Votteler TP, Dorman GW. Cervical adenitis in children due to atypical mycobacteria. *Plast Reconstr Surg* 1971;**47**:47–53 [PMID: 5538568].
- **66.** Shah MB, Haddad Jr J. Nontuberculous mycobacteria-induced parotid lymphadenitis successfully limited with clarithromycin and rifabutin. *Laryngoscope* Aug 2004;**114**(8):1435–7.
- Clark JE, Magee JG, Cant AJ. Non-tuberculous mycobacterial lymphadenopathy. Arch Dis Child 1995;72:165–6 [PMID: 7702386].
- El-Maaytah M, Shah P, Jerjes W, Upile T, Ayliffe P. Cervical lymphadenitis due to Mycobacterium malmoense. J Oral Maxillofac Surg Jul 2010;68(7):1690–4.
- Palca A, Aebi C, Weimann R, Bodmer T. Mycobacterium bohemicum cervical lymphadenitis. *Pediatr Infect Dis J* 2002;21: 982-4 [PMID: 12400532].
- Piersimoni C, Felici L, Penati V, Lacchini C. Mycobacterium malmoense in Italy. *Tuber Lung Dis* 1995;76:171–2 [PMID: 7780102].

- Kahana LM, Cole FM, Richardson H. Clinical aspects of atypical mycobacterial infection. *Can Med Assoc J* 1975;112:321–4 [PMID: 1109749].
- Hogan M, Price D, Burrage K, Pushpanathan C. Atypical mycobacterial cervical lymphadenitis with extensive local spread: a surgical disease. *Pediatr Surg Int* 2005;21:758–60 [PMID: 16133519].
- Witt O, Jackel MC, Eiffert H, Laskawi R, Eber SW. Management of atypical mycobacterial lymphadenitis after incomplete surgical excision. *Monatsschr Kinderheilkd* 1999;147:648–51.
- Falworth MS, Simpson MT. Cervical lymphadenitis in children: the role of Mycobacterium avium-intracellulare. Br J Oral Maxillofac Surg 1996;34:511-4 [PMID: 8971445].
- Tessier MH, Amoric JC, Mechinaud F, Dubesset D, Litoux P, Stalder JF. Clarithromycin for atypical mycobacterial lymphadenitis in non-immunocompromised children. *Lancet* 1994; 344:1778 [PMID: 7997032].
- 76. Green PA, von Reyn CF, Smith RP. Mycobacterium avium complex parotid lymphadenitis: successful therapy with clarithromycin and ethambutol. *Pediatr Infect Dis J* 1993;12:615–7 [PMID: 8346008].
- 77. Lesesne CB, Kaplan EN, Pearl RM, Yeager AS, Crosson FJ. Atypical mycobacterial cervical lymphadenitis – treatment with surgery and antibiotics. *Ann Plast Surg* 1981;7:207–12 [PMID: 7294670].
- Mandell F, Wright PF. Treatment of atypical mycobacterial cervical adenitis with rifampin. *Pediatrics* 1975;55:39–43 [PMID: 803310].